

Original Research Article

Bunium persicum essential oil reduced acetic acid-induced rat colitis through suppression of NF-κB pathway

Amir Rashidian^{1, 2,*}, Dorna Akbarzadeh², Jinous Asgarpanah³, Ahmadreza Dehpour^{1, 2}

¹Department of Pharmacology, School of Medicine, Tehran University of Medical Sciences, Tehran, Iran ²Experimental Medicine Research Center, Tehran University of Medical Sciences, Tehran, Iran ³Department of Pharmacognosy, Faculty of Pharmacy and Pharmaceutical Sciences, Tehran Medical Sciences, Islamic Azad University, Tehran, Iran

Article history:

Received: Dec 15, 2020 Received in revised form: Jan 09, 2021 Accepted: Jan 18, 2021 Vol. 11, No. 5, Sep-Oct 2021, 505-514. https://dx.doi.org/10.22038/ AJP.2021.18037

* Corresponding Author:

Tel: +98 21 64053237 Fax: +98 2164053237 amirrashidian63@gmail.com

Keywords:

Bunium persicum essential oil Ulcerative colitis Acetic acid NF-kB

Abstract

Objective: The aim of this study was to evaluate the antiinflammatory effect of *B. persicum* essential oil on colonic inflammation and the role of suppression of NF- κ B pathway in rat colitis induced by acetic acid solution.

Materials and Methods: Induction of acute colitis was done by intra-luminal instillation of 2 ml of acetic acid (4%) diluted in normal saline. Two hours after colitis induction, 0.2% tween 80 in normal saline, prednisolone (4 mg/kg) or *B. persicum* essential oil (100, 200, and 400 mg/kg) were administered to the rats orally and continued for 5 consecutive days. The severity of macroscopic and microscopic damages was assessed. Myeloperoxidase and TNF- α activity was evaluated by biochemical analysis and ELISA respectively and protein expression of p-NF- κ B was assessed by immunohistochemistry (IHC).

Results: Prednisolone and *B. persicum* essential oil (100, 200, and 400 mg/kg) decreased macroscopic and microscopic injuries compared to the acetic acid group. On the other hand, prednisolone and *B. persicum* essential oil (200 and 400 mg/kg) decreased the activity of MPO and TNF- α in the colon tissue of rats compared with the acetic acid group. Furthermore, they suppressed the expression of p-NF- κ B protein induced by acetic acid administration.

Conclusion: It is suggested that the anti-inflammatory effect of *B*. *persicum* essential oil on acetic acid-induced colitis in rats may be due to the suppression of NF- κ B pathway.

Please cite this paper as:

Rashidian A, Akbarzadeh D, Asgarpanah J, Dehpour A. *Bunium persicum* essential oil reduced acetic acidinduced rat colitis through suppression of NF- κ B pathway. Avicenna J Phytomed, 2021; 11(5): 505-514.

Introduction

Inflammatory bowel disease (IBD) including ulcerative colitis (UC) and Crohn's disease (CD), is an immunemediated inflammation of the gastrointestinal (GI) tract. The sign and symptom of IBD include bloody diarrhea, fever, abdominal pain and cramping and reduction of appetite (Park et al., 2017; Dejban et al., 2020). There are several factors that affect etiopathogenesis of the disease such as genetics, environment, infectious agents and dysregulation of the immune system. In other words, interaction between these factors induce inflammatory responses of intestinal mucosa that result in initiation and progression of IBD (Ananthakrishnan et al., 2018). Short and long-term treatments of IBD with current glucocorticoids drugs such as and aminosalicylates have low efficacy and high adverse effects including osteoporosis and hematological disorders (Curkovic et al., 2013). Complementary and alternative medicines have been used for centuries by peoples for the treatment of different inflammatory conditions because of their good efficacy and low side effects. Many reports have shown that plants contain different medicinal compounds with antiinflammatory effects (Chamanara et al., 2019; Rezavat et al., 2018, Goudarzi et al, 2020). Essential oils are volatile chemical compositions extracted from plants by hydrodistillation. They are used for the treatment of inflammatory conditions as an alternative medicine (Baptista-Silva et al., 2020). Bunium persicum (Bioss) popularly known in Persian as "Zireh Kohi" belongs to the family of Apiaceae that grows widely in the southeast regions of Iran (Moradi Mehrabadi and Zarshenas, 2020). The plant seeds have been traditionally used as a carminative, flavoring agent, antispasmodic, antiepileptic and stimulant of milk secretion (Zargari, 1996). Several studies have reported antinociceptive, antioxidant. anti-inflammatory, antimicrobial and antitoxoplasmosis properties of the essential oil of *B. persicum* (Haihashemi et al., 2011: Kareshk et al., 2015; Sekine et al., 2007; Talei et al., 2009). Based on the above mentioned information, the aim of this study was to evaluate antiinflammatory effect of *B. persicum* essential oil on acetic acid-induced colitis in rats.

Chemicals

Prednisolone, O-dianisidine dihydrochloride and hexadecyl trimethylammonium bromide (HTAB) were obtained from Sigma Chemical Co (St Louis, Minneapolis). Formalin solution 35% w/w and glacial acetic acid were purchased form Merck (Darmstadt, Germany). Also, 0.2% Tween 80 in saline solution was used as a vehicle for preparing suspension of prednisolone and emulsion of B. persicum essential oil.

Plant and essential oil preparation

Bunium persiucm seeds were obtained from the medicinal plant institute, Shahid Beheshti University, Tehran, Iran. A voucher specimen (No. MPH-1398) was determined by Dr Asgarpanah at the Herbarium of Faculty of Pharmacy, Pharmaceutical Sciences Branch, Islamic Azad University (IAUPS), Tehran, Iran. The essential oil was extracted from the airdried. powdered plant seeds bv hydrodistillation for 3 hr, based on the method recommended in European pharmacopoeia 23 (Council of Europe, 2002).

Analysis of the essential oil

chromatography-mass Gas spectroscopy (GC-MS) was carried out by using an HP-6890 gas chromatograph (GC) coupled with an HP-5973 Mass Selective Detector (MSD) (Agilent Technologies, Santa Clara, CA) functioning at 70 eV mode. Chemicals presents in the essential oil were identified by comparing their mass spectra with those deposited in the mass spectral libraries, including Wiley NBS75K.L and NIST/EPA/NIH (2002) version; National Institute of Standards and Technology, Gaithersburg, MD), using different search engines. The relative percentage of the oil constituents was calculated by using Peak areas (Contini et al, 2020).

Materials and Methods

Animals

Wistar rats weighing 200±20 g were provided from Pharmacology Department, School of Medicine, Tehran University of Medical Sciences, Tehran, Iran. Animals were kept in cages (at 20–23°C, with 50– 60% humidity, and 12 hr/12 hr dark/light cycle) with free access to standard animal feed and water *ad libitum*. All experiments were performed in accordance with "Principles of Laboratory Animal Care" (NIH publication 82-23, revised in 1985 and further implemented in 1996) and approved by the ethical committee of Tehran University of Medical Sciences, number 65-76-03, 01 December 2019.

Colitis induction

Induction of colitis was done based on our previous studies (Goudarzi, Partoazar et al. 2020, Rashidian, Keshavarz-Bahaghighat et al. 2019). Rats were fasted for 24 hr before colitis induction with free access to water. Animals were anesthetized using ketamine (100 mg/kg) and xylazine (10 mg/kg). Then, diluted solution of acetic acid 4% (2 ml) was intra-rectally instilled through a flexible plastic catheter with the outside diameter (2 mm) inserted 8 cm into the rectum.

Experimental plan

Rats were randomly selected into six groups, each group included six rats: Control group: without colitis induction+0.2% tween 80 in normal saline/day; Acetic acid group: 2 ml acetic acid 4%+0.2% tween 80 in normal saline/day; Prednisolone group: 2 ml acetic acid 4%+prednisolone 4 mg/kg/day; Essential oil 100 group: 2 ml acetic acid 4% +essential oil 100 mg/kg/day; Essential oil 200 group: 2 ml acetic acid 4%+essential oil 200 mg/kg/day; and Essential oil 400 group: 2 ml acetic acid 4%+essential oil 400 mg/kg/day (Hajhashemi, et al. 2011). Colitis induction was carried out on the first day and treatments were started 2 hr after induction and followed for 5 consecutive

days (Rezayat, et al. 2018). Oral gavage was used as a method of administration to the animals. Rats were killed 24 hr after the last treatment (day 6) in a CO_2 chamber and the last 8 cm of the colon from the anus was excised.

Evaluation of macroscopic injury

Colon tissue of each rat was opened lengthwise and cleaned with normal saline. The ulcer index was used for evaluating colonic damage. This index was calculated based on this formula: Ulcer index: Ulcer area (cm^2) + Ulcer severity. Ulcer area was calculated by using 3 M® surgical transparent tape for measuring the damage area of the colon. Ulcer severity was measured based on this scale: 0=no macroscopic change, 1=mucosal erythema only, 2=mild mucosal edema, slight bleeding, or slight erosion, 3=moderate edema, bleeding ulcers or erosions and 4=severe ulceration, erosions, edema, and tissue necrosis (Rashidian et al., 2014).

Evaluation of histological injury

These methods were used to prepare the colon tissue: fixation in 10% formalin, dehydration, embedding in paraffin wax, processing, cutting into 4 μ m-thick sections, and staining with hematoxylin and eosin (HE). A histopathologist, blinded to the treatment, assessed colon tissues based on the scale of 0-5 (Table 1).

Immunohistochemical analysis of pNF-kB

Phosphorylated NF-kB expression was assessed by immunohistochemistry method. Here, 4 μ m of colon slices was embedded in paraffin, deparaffinized in xylene, washed with alcohol, and finally rehydrated by phosphate buffered saline (PBS). Retrieval of antigen was performed in citrate buffer (pH 6.0) then incubated with blocking solution (3% Bovine serum albumin).

Table 1. Criteria of inflammation grading

Grades	Histological feature		
Grade 0	Normal mucosa, submucosa,		
	muscularis propria, and serosa		
	without inflammatory cells		
Grade 1	Inflammatory cells in mucosa		
	and submucosa		
Grade 2	Transmural acute inflammation		
Grade 3	Small ulcers (up to 3) with		
	acute inflammation in the wall		
Grade 4	Multiple large ulcers with		
	transmural inflammation		
Grade 5	Extensive ulceration with		
	necrosis of the entire wall or		
	part of it, transmural		
	inflammation, and irregular		
	villous mucosal surface		

The incubation of slides was done using mouse monoclonal IgG1 (kappa light chain) p-NF-kB p65 (27. Ser 536) (SC136548) Primary antibody (1:100 dilution), at 4°C overnight. Then, the slides were washed four times with 3% H₂O₂ at Thereafter. room temperature. the incubation process was done with mouse IgG kappa-binding protein (m-IgG kBP) conjugated to horseradish peroxidase (HRP) (1:50 dilution) antibody (Santa Cruz Biotechnology, USA) for 1 hr After washing the slides with PBS, they were stained with diaminobenzidine solution (DAB; Boster Biological Technology, USA). After that, staining was stopped by distilled water and counterstaining was performed bv hematoxvlin. А histopathologist unaware to the treatment assessed colonic tissues by the previous scoring system (Allred, et al. 1998). Immunohistochemical scores were calculated based on the sum of a proportion score (percentage of positive stained cells as none = 0, below 1% = 1, 1-10% = 2, 11-33% = 3, 34-66% = 4, and 67-100% = 5) and an intensity score (none=0, weak=1, intermediate=2, and strong=3). The numerical score rating was as follows: positive=2–3, negative=0-1, weak positive=4-6, and strong positive=7-8.

Evaluating of TNF-*α* activity

The activity of TNF- α was evaluated by using rat TNF- α enzyme-linked

immunosorbent assay (ELISA) kit according the manufacturer's to instructions (CUSABIO Technology LLC., USA). The pieces of colonic tissues were homogenized in 50 mmol/L ice-cold potassium phosphate buffer (pH 6.0); then, homogenate was centrifuged at 4°C for 20 min. Then, supernatant was extracted and stored at -80° C. TNF- α level is reported as picogram per milligram.

Evaluating of MPO activity

The assessment of myeloperoxidase (MPO) activity in the colon tissue, was carried out by the method formerly described (Bradley 1982). A 0.1-g section from the tissue was homogenized in 1 ml of potassium phosphate (pH 6) containing 0.5% HTAB. Then, the buffer was added to the final volume of 5 ml, and the homogenate was sonicated for 10 sec in an ice bath. Afterward, the homogenate was centrifuged at 15,000 rpm, at 4°C for 15 min. Then, 0.1 ml of the supernatant was diluted by phosphate buffer saline (50 mM, pH 6), containing 0.0005% hydrogen peroxide and 0.167 mg/ml odianisidine dihydrochloride to the final volume of 3 ml. Eventually, the change in the suspension absorption at 460 nm was measured by a spectrophotometer. MPO activity is reported as unit per gram.

Statistical analysis

The data was analyzed by using GraphPad Prism (Ver.5.04). The differences among groups were identified by one-way analysis of variance (ANOVA) followed by Tukey's *post hoc* test, and s p<0.05 was considered significant. All data are presented as mean±SEM.

Results

Essential oil analysis

Eight compounds were characterized in the plant seeds essential oil by GC/MS analysis (Table 2). Among them, four compounds were considered to be the main compounds including p-cumin aldehyde (29.41%), cuminic alcohol (22.91%), γterpinene (12.98%) and carvacrol (12.13%).

Table 2. Constituents of the essential oil of *B. persicum*.

No	Compound	Content (%)	Retention index
1	β-Pinene	4.22	974
2	p-Cymene	2.63	1021
3	γ-Terpinene	12.98	1057
4	p-Cumin aldehyde	29.41	1247
5	Cuminic alcohol	22.91	1289
6	3-Phenyl-2-butanol	12.05	1296
7	Carvacrol	12.13	1297
8	cis-Sabinyl acetate	0.42	1329

Macroscopic results

None of the animals died after receiving 4% acetic acid (2 ml). After macroscopic evaluation of the colon, no epithelium injury was seen in the control group, but the acetic acid group showed severe mucosal damage along with necrosis. On the other hand, administration of prednisolone or B. persicum essential oil led to reduction of macroscopic injury compared to the acetic acid group (Figure 1A). As shown in Figure 1B, induction of colitis led to an increase in ulcer index (summation of ulcer area and ulcer severity) compared to the control (p<0.001). group In contrast. administration of prednisolone (4 mg/kg) or B. persicum essential oil (100, 200 and 400 mg/kg) reduced ulcer index compared with the acetic acid group (p<0.05, p<0.001).

Histopathological results

The colon histopathological damage was graded on a scale of zero to five as shown in Table 1. As shown in Figure 2, the control group revealed normal mucosa, submucosal, muscularis propria and serosa without inflammation and necrosis. On the other hand, induction of colitis resulted in damage to the epithelium, extensive ulceration with necrosis of the entire wall or part of it and inflammatory cells infiltration neutrophils. such as In contrast. administration of prednisolone (4 mg/kg) and B. persicum essential oil (200 and 400 reduced epithelium mg/kg) damage, necrosis and infiltration of neutrophils. Moreover, B. persicum essential oil (100 mg/kg) administration did not reduce histopathological damage compared to the acetic acid group.

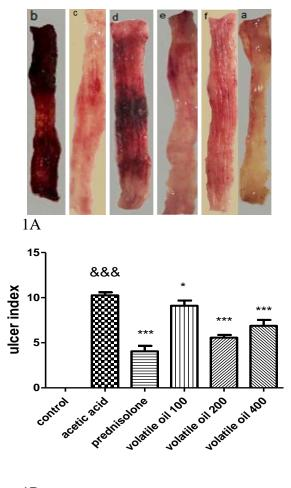



Figure 1A. Images of colon tissue six days after induction of colitis by acetic acid. a, control; b, acetic acid; c, prednisolone (4 mg/kg) ; d-f; *B. persicum* essential oil 100, 200, and 400 mg/kg, respectively. 1B. Effect of prednisolone (4 mg/kg); d-f; *B. persicum* essential oil (100, 200, and 400 mg/kg) on ulcer index. Results are presented as mean±SEM; (n = 6 rats/group). $^{\&\&\&}$ p<0.001 compared to the control group, ***p<0.001 and *p<0.05 compared to the acetic acid group. The analysis was done by one-way analysis of variance (ANOVA) followed by Tukey's *post hoc* test.

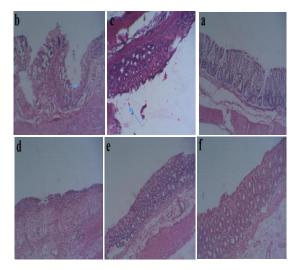

Figure 2. Pathological characteristics of the colon tissue of rats. Representative hematoxylin and eosin stained of colon sections. Magnifications: $\times 10$. a, control; b, acetic acid; c, prednisolone (4 mg/kg); d-f; *B. persicum* essential oil (100, 200, and 400 mg/kg), respectively.

Immunohistochemical results

Figure 3A and В revealed immunohistochemical staining of pNF-κB. As it is shown, the expression of pNF- κ B positive cells (brown colors) were not observed in the colon tissue of the control group. But, induction of colitis by acetic acid led to an increase in the expression of pNF-kB positive cells (brown colors) compared to the control group (p<0.001). On the other hand, administration of prednisolone (4 mg/kg) or B. persicum essential oil (200 and 400 mg/kg) reduced the expression of pNF-kB positive cells (brown colors) significantly (p<0.001, p<0.01, respectively). In addition, administration of B. persicum essential oil (100 mg/kg) did not significantly reduce the increased expression of pNF-kB positive cells (brown colors) compared with the acetic acid group (p>0.05).

TNF-*α* assessment results

As it is depicted in Figure 4, the level of TNF- α was low in the control group. Induction of colitis by acetic acid caused significant increases in the level of TNF- α compared to the control group (p<0.001). On the other hand, administration of prednisolone (4 mg/kg) and *B. persicum*

essential oil (200 and 400 mg/kg) significantly decreased the level of TNF- α compared with the acetic acid group (p<00.01 and p<0.01 respectively). In addition, administration of *B. persicum* essential oil (100 mg/kg) did not significantly decrease the increased level of TNF- α compared with the acetic acid group (p>0.05).

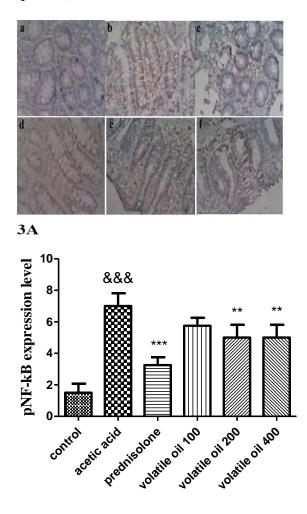

3B

Figure 3. Immunohistochemical analysis of pNF- κ B expression in the colon tissue of rats. A Immunohistochemical staining of colon tissue sections for pNF- κ B (×40). a, control; b, acetic acid; c prednisolone (4 mg/kg); d-f; *B. persicum* essential oil (100, 200, and 400 mg/kg), respectively. B pNF- κ B positive cells (brown colors) expression in the colon tissue. Results are means±SEM; (n=6 rats/group). &&&p<0.01 compared to the control group, **p<0.01 compared to the acetic acid group. The statistical analysis was done by one-way analysis of variance (ANOVA) followed by Tukey's *post hoc* test.

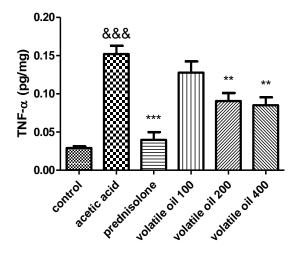

Figure 4. ELISA measurement of Tumor necrosis factor- α (TNF- α) activity in the colon tissue of rats. Results are expressed as mean±SEM; (n=6 rats/group). &&&p<0.001 compared to the control group, ***p<0.001 and **p<0.01 compared to the acetic acid group. The statistical analysis was done by one-way analysis of variance (ANOVA) followed by Tukey's *post hoc* test.

Myeloperoxidase (MPO) assessment results

As shown in Figure 5, induction of colitis by acetic acid led to significant increases in the activity of MPO enzyme compared to the control group (p<0.001). In contrast, animals treated with prednisolone (4 mg/kg)) or *B. persicum* essential oil (200 and 400 mg/kg) decreased the activity of MPO in the colon tissue of rats compared with the acetic acid group (p<0.01 and p<0.01 respectively). In addition, *B. persicum* essential oil (100 mg/kg) did not significantly reduce the activity of MPO enzyme compared to the acetic acid group (p>0.05).

Discussion

This study showed that *Bunium persicum* essential oil reversed colonic damage induced by acetic acid in a rat model of colitis through reduction of macroscopic lesion, microscopic injury and MPO enzyme activity as well as the level of inflammatory mediator TNF- α and overexpression of nuclear transcription factor NF- κ B.

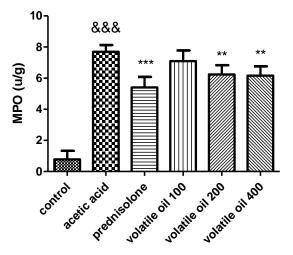

Figure 5. Effect of *B. persicum* essential oil (100, 200, and 400 mg/kg) and prednisolone (4 mg/kg) on MPO activity in the colon tissue of rats. Results are expressed as mean \pm SEM; (n=6 rats/group). ***p<0.001 compared to the control group, ***p<0.001 and **p<0.01 compared to the acetic acid group. The statistical analysis was done by one-way analysis of variance (ANOVA) followed by Tukey's *post hoc* test.

Also, the results of this study are in accordance with the previous evaluation on the anti-inflammatory properties of B. persicum essential oil against carrageenaninduced rat paw edema and croton oilinduced ear edema (Haihashemi et al., 2011). Acetic acid is one of the important chemicals used for induction of colitis in such laboratory animals as rats. Intracolonic instillation of acetic acid caused mucosal ulceration, necrosis, crypt destruction. edema and transmural inflammation in the colon tissue (Chamanara et al., 2019). In the current study, intraluminal administration of acetic acid led to destruction epithelial layer, necrosis and inflammatory cells infiltration such as neutrophils. Instead, B. persicum essential oil decreased macroscopic lesions and histological signs of inflammation such as edema, transmural inflammation and necrosis.

The nuclear transcription factor kappaB (NF- κ B) is one of the most important regulators in the immunological responses of colon mucosa. After colitis induction, NF- κ B is activated and induces the expression of some pro-inflammatory

genes results in the production of various cytokines (Dou et al., 2013). It has been shown that some constituents such as NF- κ B blockers (corticosteroids) suppress NF- κ B signaling pathway results in the inhibition of inflammatory cascades (Du et al., 2017; Fu et al., 2017). This study showed that administration of *B. persicum* essential oil led to a significant reduction of NF-kB expression in the colon tissue of acetic acid induced colitis in animals.

Tumor necrosis factor- α (TNF- α) is one of the most important pro-inflammatory mediators that plays a key role in the development and progression of IBD. In addition, it has been shown that there is a genetic association between high levels of TNF- α and IBD severity (Sands and Recent studies have Kaplan. 2007). revealed that blocking of TNF- α activity results in the reduction of inflammation in the colon in both experimental colitis model and patients with ulcerative colitis (Lv et al., 2014; Rashidian et al., 2019). This study showed that B. persicum essential oil significantly reduced the high level of TNF- α in the colon tissue of acetic acid-induced colitis.

Myeloperoxidase (MPO) is a proteolytic enzyme with a molecular weight of 140kDa that exists in neutrophil granulocytes. After colitis induction, the activated neutrophils release this enzyme which results in the interaction between hydrogen peroxide and chloride ions and hypochlorous acid formation ultimately leading to the colon oxidative damage (Kannan and Guruvayoorappan, 2013; Prabhu and Guruvayoorappan, 2014). Measurement of MPO enzyme plays an important role in identifying the extent of damage to colon tissue (Klebanoff et al., 2013). The results of this study revealed that administration of B. persicum essential oil reduced the activity of MPO enzyme in the colon tissue after induction of colitis with acetic acid.

Phytochemical screening of *B. persicum* essential oil indicated different constituents such as p-cuminaldehyde, Cuminic alcohol,

γ-terpinene, β -pinene, p-cymene and carvacrol. Cuminaldehyde one of the active constituents existing in the essential oil has revealed anti-inflammatory effect through inhibition of mRNA expression of proinflammatory cytokines such as interleukin 1 and 6, inducible nitric oxide synthase and cyclooxygenase type II. In addition, cuminaldehyde reduced protein levels of NF-κB, phosphorylated extracellular signal regulated kinase and phosphorylated c-Jun N-terminal Kinase in lipopolysaccharide-induced inflammation in cultured macrophage cells (Curkovic et al., 2013; Ebada, 2017). Furthermore, it has been shown that γ -terpinene reduced paw edema induced by agents such as carrageenan, prostaglandin-E2, histamine, or bradykinin. In addition, y-terpinene decreased neutrophil migration as well as production of interleukin-1 β and TNF- α in carrageenan-induced peritonitis in mice (de Oliveira Ramalho et al., 2015). Bonjardim et al have shown anti-inflammatory effect of p-cymene that was mediated through reduction of leukocyte migration in carrageenan-induced mice paw edema (Bonjardim et al., 2012). Lima et al have anti-inflammatory effect shown of carvacrol in the complete Freund's adjuvant (CFA)-induced paw inflammation in mice that was mediated through decreasing the level of IL-1 β and PGE2 and increasing the level of IL-10 (da Silva Lima et al., 2013).

In conclusion, this study displays that *B.* persicum essential oil reduced acetic acidinduced colitis in rats that was mediated through suppression of NF- κ B signaling pathway. This anti-inflammatory activity may be because of the presence of some constituents such as cuminaldehyde, γ terpinene, p-cymene and carvacrol, which are known to have anti-inflammatory activity. Nevertheless, it is needed to assess more about the molecular mechanism of *B.* persicum essential oil and its isolated compounds as a supplement in the treatment of IBD.

Conflicts of interest

The authors have declared that there is no conflict of interest.

References

- Allred D, Harvey JM, Berardo M, Clark GM. 1998. Prognostic and predictive factors in breast cancer by immunohistochemical analysis. Mod Pathol, 11: 155-168.
- Ananthakrishnan AN, Bernstein CN, Iliopoulos
 D, Macpherson A, Neurath MF, Raja Ali
 RA, Vavricka SR, Fiocchi C. 2018.
 Environmental triggers in IBD: a review of
 progress and evidence. Nat Rev
 Gastroenterol Hepatol, 15: 39-49.
- Baptista-Silva S, Borges S, Ramos OL, Pintado M, Sarmento B. 2020. The progress of essential oils as potential therapeutic agents: a review. J Essent Oil Res, 32: 279-295.
- Bonjardim LR, Cunha ES, Guimarães AG, Santana MF, Oliveira MGB, Serafini MR, Araújo AAS, Antoniolli AR, Cavalcanti SCH, Santos MRV, Quintans-Júnior LJ. 2012. Evaluation of the anti-inflammatory and antinociceptive properties of p-cymene in mice. Z Naturforsch C J Biosci, 67: 15-21.
- Bradley P, Priebat DA, Christensen RD, Rothstein G. 1982. Measurement of cutaneous inflammation: estimation of neutrophil content with an enzyme marker. J Invest Dermatol, 78: 206-209.
- Chamanara M, Abdollahi A, Rezayat SM, Ghazi-Khansari M, Dehpour Nassireslami E, Rashidian A. 2019. Thymol reduces acetic acid-induced inflammatory response through inhibition of NF-kB signaling pathway in rat colon tissue. Inflammopharmacology, 27: 1275-1283.
- Contini A, Di Bello D, Azzarà A, Giovanelli S, D'Urso G, Piaggi S, Pinto B, Pistelli L, Scarpato R, Testi S. 2020. Assessing the cytotoxic/genotoxic activity and estrogenic/antiestrogenic potential of essential oils from seven aromatic plants. Food Chem Toxicol, 138: 111205.
- Curkovic I, Egbring M, Kullak-Ublick GA. 2013. Risks of inflammatory bowel disease treatment with glucocorticosteroids and aminosalicylates. Dig Dis, 31: 368-373.
- Da Silva Lima M, Quintans-Júnior LJ, Alcântara de Santana W, Martins Kaneto C, Pereira Soares MB, Flora Villarreal C. 2013. Anti-inflammatory effects of

carvacrol: evidence for a key role of interleukin-10. Eur J Pharmacol, 699: 112-117.

- De Oliveira Ramalho TR, De Oliveira MTP, Luisa de Araujo Lima A, Bezerra-Santos CR, Piuvezam MR. 2015. Gammaterpinene modulates acute inflammatory response in mice. Planta Med, 81: 1248-1254.
- Dejban P, Sahraei M, Chamanara M, Dehpour AR, Rashidian A. 2020. Anti-inflammatory effect of amitriptyline in a rat model of acetic acid-induced colitis: the involvement of the TLR4/NF-kB signaling pathway. Fundam Clin Pharmacol, Online ahead of print.
- Determination of essential oils in vegetable drugs. European Pharmacopoeia. 4th ed. Strasbourg, France: European Directorate for the quality of Medicines, Council of Europe Editions, 2002: 183–184.
- Dou W, Zhang J, Sun A, Zhang E, Ding L, Mukherjee S, Wei X, Chou G, Wang ZT, Mani S. 2013. Protective effect of naringenin against experimental colitis via suppression of Toll-like receptor 4/NF-κB signalling. Br J Nutr, 110: 599-608.
- Du X, Chen W, Wang Y, Chen C, Guo L, Ju R, Li J, Zhang D, Zhu J, Ye C. 2017. Therapeutic efficacy of carboxyamidotriazole on 2 6-4 trinitrobenzene sulfonic acid-induced colitis model is associated with the inhibition of NLRP3 inflammasome and NF-_KB activation. Int Immunopharmacol, 45: 16-25.
- Ebada ME. 2017. Cuminaldehyde: A potential drug candidate. J Pharmacol Clin Res, 2: 1-4.
- Fu Y, Ma J, Shi X, Song XY, Yang Y, Xiao S, Li J, Gu WJ, Huang Z, Zhang J, Chen J. 2017. A novel pyrazole-containing indolizine derivative suppresses NF-κB activation and protects against TNBSinduced colitis via a PPAR-γ-dependent pathway. Biochem Pharmacol, 135: 126-138.
- Goudarzi R, Partoazar A, Mumtaz F, Yousefi-Manesh H, Abdollahi A, Dehpour AR, Rashidian A. 2020. Arthrocen, an avocadosoy unsaponifiable agent, improves acetic acid-induced colitis in rat by inhibition of NF-kB signaling pathway. J Food Biochem, e13244.

Hajhashemi V, Sajjadi SE, Zomorodkia M.

2011. Antinociceptive and antiinflammatory activities of Bunium persicum essential oil, hydroalcoholic and polyphenolic extracts in animal models. Pharm Biol, 49: 146-151.

- Kannan N, Guruvayoorappan C. 2013. Protective effect of Bauhinia tomentosa on acetic acid induced ulcerative colitis by regulating antioxidant and inflammatory mediators. Int Immunopharmacol, 16: 57-66.
- Kareshk AT, Keyhani A, Mahmoudvand H, Tavakoli Oliaei R, Asadi A, Andishmand M, Azzizian H, Babaei Z, Zia-Ali N. 2015.
 Efficacy of the Bunium persicum (Boiss) essential oil against acute toxoplasmosis in mice model. Iran J Parasitol, 10: 625-631.
- Klebanoff SJ, Kettle AJ, Rosen H, winterbourne CC, Nauseef WM. 2013. Myeloperoxidase: a front-line defender against phagocytosed microorganisms. J Leukoc Biol, 93: 185-198.
- Lv R, Qiao W, Wu Z, Wang Y, Dai S, Liu Q, Zheng S. 2014. Tumor necrosis factor alpha blocking agents as treatment for ulcerative colitis intolerant or refractory to conventional medical therapy: a metaanalysis. PloS one, 9: e86692.
- Moradi Mehrabadi M, Zarshenas MM. 2020. A Concise overview of phytochemistry, pharmacology and clinical aspects of Persian Cumin; Bunium persicum (Boiss.) B.Fedtsch. Curr Drug Discov Technol, Online ahead of print.
- Park JH, Peyrin-Biroulet L, Eisenhut M, Shin J. 2017. IBD immunopathogenesis: a comprehensive review of inflammatory molecules. Autoimmun Rev, 16: 416-426.
- Prabhu V, Guruvayoorappan C. 2014. Protective effect of marine mangrove Rhizophora apiculata on acetic acid induced experimental colitis by regulating antioxidant enzymes, inflammatory mediators and nuclear factor-kappa B subunits. Int

Immunopharmacol, 18: 124-134.

- Rashidian A, Keshavarz-Bahaghighat H, Abdollahi A, Chamanara M, Faghir-Ghanesefat H, Hoseini-Ahmadabadi M, Dehpour AR. 2019. Agmatine ameliorates acetic acid-induced colitis in rats: involvement of nitrergic system. Immunopharmacol Immunotoxicol, 41: 242-249.
- Rashidian A, Mehrzadi S, ghannadi A, Mahzooni P, Sadr S, Minaiyan M. 2014. Protective effect of ginger volatile oil against acetic acid-induced colitis in rats: a light microscopic evaluation. J Integr Med, 12: 115-120.
- Rashidian A, Rashki A, Abdollahi A, Haddadi NS, Chamanara M, Mumtaz F, Dehpour AR. 2019. Dapsone reduced acetic acidinduced inflammatory response in rat colon tissue through inhibition of NF-kB signaling pathway. Immunopharmacol Immunotoxicol, 41: 607-613.
- Rezavat SM, Dehpour A-R, Motamed SM, Yazdanparast Chamanara M. M. Sahebgharani M, Rashidian A. 2018. Foeniculum vulgare essential oil ameliorates acetic acid-induced colitis in rats through the inhibition of NF-kB pathway. Inflammopharmacology, 26: 851-859.
- Sands BE, Kaplan GG. 2007. The role of TNFα in ulcerative colitis. J Clin Pharmacol, 47: 930-941.
- Sekine T, Sugano M, Majid A, Fujii Y. 2007. Antifungal effects of volatile compounds from black zira (Bunium persicum) and other spices and herbs. J Chem Ecol, 33: 2123-2132.
- Talei GR, Mosavi Z. 2009. Chemical composition and antibacterial activity of Bunium persicum from west of Iran. Asian J Chem, 21: 4749-4754.
- Zargari A. 1996. Medicinal Plants. 6 [sup] th ed, pp. 520-521, Tehran, Tehran University Publications.