

Original Research Paper

# Effect of the aqueous extract of *Foeniculum vulgare* (fennel) on the kidney in experimental PCOS female rats

Somayyeh Sadrefozalayi<sup>1\*</sup>, Farah Farokhi<sup>1</sup>

<sup>1</sup>Department of Biology, Faculty of science, Urmia University, Urmia, I. R. Iran

#### Article history:

Received: Dec 31, 2012 Received in revised form: Jun 1, 2013 Accepted: Aug 23, 2013 Vol. 4, No. 2, Mar-Apr 2014, 110-117

\* Corresponding Author: Tel: 09373678229

Fax: +984412752172 sfozala@gmail.com

#### Keywords:

Estradiol-Valerate Foeniculum vulgare Kidney Rat

## Abstract

**Objective**: *Foeniculum vulgare* seed (*F. vulgare*) is an herbal plant which is used with phytoestrogene compounds for polycystic ovary syndrome (PCOS) treatment. In this research, renoprotective effect of the aqueous extract of *Foeniculum vulgare* (AEF) in experimental PCOS female rats is studied.

**Materials and Methods:** Forty female rats were randomly divided into five groups. The first group served as control, was injected with an equivalent volume (0.2 ml) of normal saline, and received normal diet. Animals in the second group were non poly cystic ovary syndrome (PCOS) rats which were treated with intragastric administration of aqueous extract of *F. vulgare* (150 mg/kg b.w.). In the third group, the rats were treated with intraperitoneal injection of estradiolvalerate (EV) (4 mg in 0.2 ml of sesame oil). The fourth groups were treated with EV and AEF (150mg/kg bw) with the same route. The fifth groups were treated with EV and AEF (100mg/kg bw). After 4 weeks of study, all of the rats were sacrificed, their kidneys tissues were processed for light microscopy, and some biochemical parameters of serum were measured.

**Results**: The mean values of blood urea nitrogen in PCOS rats treated with low dose of AEF and EV and non-treated, was significantly (p<0.05) increased compared with non-PCOS and PCOS rats treated with high dose of AEF. Moreover, histopathological changes of kidney samples were comparable in PCOS rats with respect to treated groups with AEF.

**Conclusion**: Aqueous extract of fennel seed showed the beneficial effect (especially at dose of 150 mg/kg b.w.) on renal function in PCOS rats.

*Please cite this paper as:* 

Sadrefozalayi S, Farokhi F. Effect of the aqueous extract of *Foeniculum vulgare* (fennel) on the kidney in experimental PCOS female rats. Avicenna J Phytomed, 2014; 4 (2): 110-117.

## Introduction

Fennel (Foeniculum vulgare) is a well known Mediterranean aromatic plant, which is used in traditional medicine and as a spice. Diuretic, analgesic, and antipyretic activities have also been found in the fennel fruit as well as antioxidant activity (Choi et al., 2004). Essential oils are mainly concentrated in the mericarps and provide the unique aroma and taste (Siahi et al., Phytoestrogene 2009). is an active biological substance which can act similar to estrogen (Siahi et al., 2009). It also increases milk flaw and libido and relives menopausal symptoms in women (Khani et al., 2011). Both infusions and essential oils obtained from the fruits and the aerial parts of the plant, in fact, are included in the herbalist armamentarium for their relaxant, estrogenic, analgesic, and anti-inflammatory properties (Ostad et al., 2001).

Estradiol valerate is a synthetic ester from 17β-estradiol which behaves as a prodrug, being cleared by esterase in blood plasma and the liver into 17β-estradiol and valeric acide (Düsterberg and Nishino, 1982). Polycystic ovary syndrome (PCOS) is a metabolic and reproduction disorder with characteristic features including hyperandrogenism, irregular menstrual. insulin resistance, obesity, hirsutism, and acne (Albert-Puelo ,1980). Anovulation due to PCOS is the most common cause of infertility in women (Engman et al., 2005). Long-term PCOS increases the risk of hyperplasia, endometrial cancer, metabolic syndrome, type 2 diabetes and cardiac arrest during sleep (Franks et al., 1995).

PCOS women are one of the groups in high-risk of type 2 diabetes (Mirzayi and Kazemi, 2007). Majority of diabetic patients are at risk of kidney disease (Castro et al., 2009; Chadban, 2010). Metabolic syndrome and hormonal disturbances are prevalent findings among PCOS women. Metabolic syndrome is a group of conditions including obesity, high blood pressure, blood fat abnormality, and borderline high blood sugar and insulin levels, which together increase chances of cardiovascular disease and type 2 diabetes (Lau et al., 2006; Mirzayi and Kazemi, 2007). Most of diabetic patients have kinds of kidney disorders (Castro et al., 2009). Administration of estradiol valerate causes further increases in lipid levels, which lead to progressive renal injury (Stevenson et al., 2000). Nowadays, many medicines are used for PCOS treatment (Robert et al., 2008) but the use of herbal medicines has always been considered. The aim of this research is the study of the renoprotective effect of the aqueous extract of Foeniculum vulgare in PCOS female rats.

# Materials and Methods Preparation of plant and extraction

Foeniculum vulgare seeds were bought from market and identified by botanists in the Herbarium of Biology Department at Urmia University with herbarium number of 4843. The samples were ground by an electrical mill. The aqueous extract was prepared by cold maceration of 100 g of powdered in 400 ml of distilled water for 24 h. Then. the extract was filtered. concentrated, dried in vacuum, and the residue was stored in a refrigerator at 2-8 °C for use in subsequent experiments. 3.2 g dried F. vulgare powder was obtained per 100 g F. vulgare seeds. This powder was stored at 4 °C until required for use. For the preparation of gavaged extract, this powder was solved in specific volume of normal saline. Multiple-doses of F. vulgare at doses of 150 mg/kg b.w. (body weight) and 100 mg/kg b.w. administered (European Food Safety Authority (EFSA), 2009).

## Chemicals and drugs

Estradiol valerate was purchased from Abureyhan Company. Normal saline and citrate buffer were acquired from Iran Darupakhsh Company, ethanol from Pakdis Iran Company, and other materials were purchased from Merk Company, Germany.

#### **Experimental protocol**

The current study was conducted on 40 healthy adult female Wistar rats weighing  $200\pm20$  g. These animals were purchased from Pasteur Institute, Iran and kept in animal house of Urmia University. They were kept at  $20\pm5$  °C, relative humidity of  $30\pm5\%$  and light/dark cycle for 12 h. Animals were randomly allocated to five groups and treated as follows:

#### **Biochemical analysis**

At the end of the study, the animals were sacrificed and blood samples were transferred to tubes and immediately centrifuged (2500 rpm/10 min). Serum samples were stored at -20 °C in form of frozen for biochemical analyses. Urea and creatinine were determined with the use of commercially available kits (Pars Azmoon, Tehran, Iran).

#### Histological study

For histological study, the kidneys were removed and fixed in formol 10%. After tissue processing, the samples were blocked in paraffin. Transverse serial sections (5-µm thick) were prepared and 1/10 sections selected, transferred to slides and stained by hematoxylin and eosin (H&E). The sections were studied microscopically for the evaluation of histopathological changes (Hemati et al., 2012).

#### Statistical analysis

All values were expressed as mean±SEM. The differences were compared using one-way analysis of variance (ANOVA) followed by Tukeys multiple comparison tests. p-value<0.05 was considered significant.

#### Results

Figure 1 summarizes the results of analyzing serum creatinine in different groups. This figure shows that serum creatinine levels did not change in different groups. While Figure 2 shows that level of urea in PCOS rats was significantly (p<0.05) elevated in comparison with control groups. Furthermore, serum urea levels were decreased in PCOS rats which were treated with *F. vulgare* at dose of 150 mg/b.w. Serum level of urea remained elevated in the PCOS rats which were treated with *F. vulgare* at dose of 100 mg/b.w. compared with control groups.

Histopathology findings: Histology of kidney in control and non PCOS rats which was treated with extract of *F. vulgare* (150 mg/kg b.w.) showed normal structure (Figure 3).

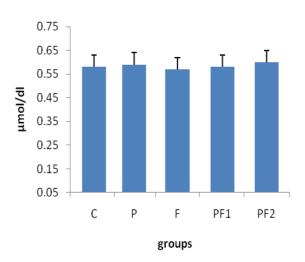

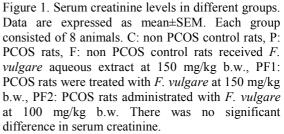

AJP, Vol. 4, No. 2, Mar-Apr 2014

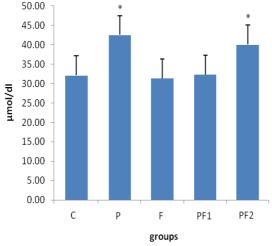

Effect of *F. vulgare* extract on the kidney in female rats

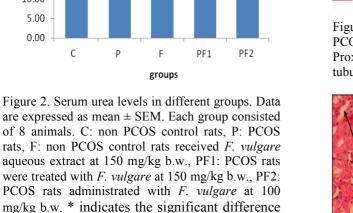

In PCOS rats, kidney sections showed mild thickening of the basement membrane along with mild change in the density of Mesangial cells, atrophy of glomerular capillaries with increased Bowman's space (urinary space), and acute tubular necrosis (ATN). Moreover, presence of lymphatic cells in the connective tissue of around tubules indicates the presence of inflammation in the kidney (Figure 4). The groups that were treated with extract of F. vulgare (150 and 100 mg/kg b.w) showed features of healing, i.e., normal glomerulus, normal basement membrane, and capillaries (Figure 5). Moreover, Bowman's space (urinary space) and acute tubular necrosis (ATN) were improved towards normal condition after treatment with F. vulgare (150 and 100 mg/kg b.w.) (Figure 6).

between groups P and PF1 vs. control group

(p<0.05).

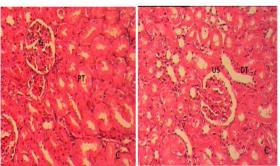

Figure 3. Cross section of kidney in C: control non PCOS rats (H&E×100), G: glomerulus, PT: Proximal convoluted tubules, DT: Distal convoluted tubule, US: Urinary space.

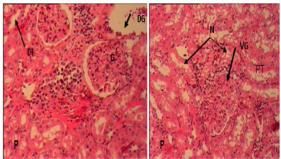

Figure 4. Cross section of kidney in (P), PCOS rats (H&E×100), G: glomerulus, PT: Proximal convoluted tubules, DT: Distal convoluted tubule, L: Lymphocyte, DG: Destroyed glomerulus, VG: Vacuolated glomerulus, N: necrosis in proximal tubule.

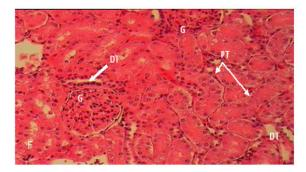

Figure 5. Cross section of kidney in (F) non PCOS rats treated with aqueous extract of *F. vulgare* at 150 mg/kg b.w. dose, (H&E×100) , G: glomerulus, PT: Proximal convoluted tubules, DT: Distal convoluted tubule.

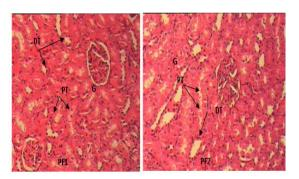

Figure 6. Cross section of kidney in PCOS rats treated with aqueous extract of *F. vulgare* at 150 mg/kg b.w. dose in PF1 and, at 100 mg/kg b.w. dose in PF2 rats (H& $E\times100$ ), G: glomerulus, PT: Proximal convoluted tubules, DT: Distal convoluted tubule.

## Discussion

In adult women with PCOS, metabolic syndrome is generally accompanied by hormonal disturbances such as elevated levels of serum androgen (Ehrmann, 2005). Moreover, they have a high incidence of hypertension and are at increased risk of renal diseases (Baylis, 1994). The kidneys can be affected by androgens. Mesangial cells, glomeruli, proximal tubules, and cortical collecting ducts contain androgen receptor (Quan et al., 2004). Testosterone can mediate renal injury in females. The concept that androgens may also be harmful to kidneys of females is important because postmenopausal women may produce more androgens as they age (Quinkler et al., 2003).

Treatment of rats with dihydrotestosterone increases proximal sodium reabsorption and blood pressure 1994). Blood pressure (Baylis, can modulate renal injury. Thus, in PCOS models, elevated androgen levels, can mediate renal injury. Current studv confirmed that renal injury in form of acute tubular necrosis with inflammations and presence of lymphatic cells in PCOS

models. Also, in these groups, the mean level of urea was increased.

Estradiol has anti-inflammatory properties (Alvarez et al., 2002), which can protect glomeruli from increased transmission of the systemic blood pressure and protect kidneys against increased glomerular capillary pressure. Recently, it has been speculated that female sex hormones, such as estrogens, may be responsible for the lower susceptibility of women to progressive renal injury (Silbiger and Neugarten, 1995). External steroid hormones can be an effective treatment for repressing diabetic nephropathy (Antus et al., 2005).

There is a growing interest, both in the industry and scientific research, for aromatic and medicinal plants because of their antimicrobial and antioxidant properties (Oktay et al., 2010). These are due to many active properties phytochemicals including flavonoids. terpenoids, carotenoids, coumarins, and curcumines (Ramawat and Goyal, 2008). These bioactive principles have also been using confirmed modern analytical techniques (Boskabady et al., 2002; Choi et al., 2004). Herbal drugs and essential oils of fennel have hepatoprotective effects (Ozbek et al., 2003). Phytoestrogens which have been used as estrogenic agents has been considered in treating of metabolic and hormonal abnormalities of women with polycystic ovary syndrome (PCOS) (Bhathena et al., 2002). Phythoestrogen replacement may have a protective effect against oxidative stress and renal disease. Phytoestrogens are structurally similar to endogenous estrogen and have affinity to estrogen receptors.

There are various types of phytoestrogens such as isoflavones, prenylated flavonoids, and coumestans. Essential oils of the fruits of fennel *(Foeniculum vulgare)* constituents possess

antimicrobial and antioxidant activities (Abdelaaty et al., 2011). Both infusions and essential oils obtained from the fruits and the aerial parts of the plant, in fact, are included in the herbalist armamentarium for their relaxant, estrogenic, analgesic, and anti-inflammatory properties (Boskabady et al., 2002). Flavonoid phytochemicals act as both agonists and antagonists of the human estrogen receptors which elicit antagonistic effects on estrogen signaling independent of direct receptor binding (Rosenblum and Saubern, 1993). Estradiol is usually thought to be renoprotective. 17β-estradiol inhibits apoptosis and transforming growth factor activity and expression (Negulescu et al., 2002). However, with low nitric oxide and high angiotensin II, estradiol exacerbates renal injury. In addition, in women, oral contraceptives increase blood pressure and albumin excretion and occasionally result in hypertension and renal damage (Ribstein et al., 1999). Thus, F. vulgare with phytoestrogen components could protect kidney disorders which are revealed in this research. In these groups, all of renal injury symptoms were improved. Diuretic property of F. vulgare has been announced in traditional medicine (Bekhradi, 2004). Our findings revealed that F. vulgare increased kidney activity and decreased urea rate. In this case, our results confirm traditional medicine evidences.

*F. vulgare* has a protective effect on the kidney during progressive glomerulosclerosis in the female PCOS rats. Further studies are clearly needed to assess the potential applicability of these experimental findings in clinical setting.

### Acknowledgment

This study was part of an MSc student thesis and supported by a grant from Research Council of Urmia University, Urmia, Iran. The authors would like to thank Mr. Farhang Pagoh, expert in biochemistry laboratory, Veterinary Department, Urmia University, for providing laboratory Facilities, and special thanks to University Research Council for financially supporting this research.

## **Conflict of interests**

There is not any conflict of interest in this study.

## References

- Abdelaaty A, Shahat AA, Ibrahim AY, Hendawy SF, Omer EA, Hammouda FM, Abdel-Rahman FH and Mahmoud A. Saleh MA. 2011. Chemical Composition, Antimicrobial and Antioxidant Activities of Essential Oils from Organically Cultivated *Fennel* Cultivars, Molecules, 16, 1366-1377.
- Albert-Puelo M, 1980.*Fennel* and anise as estrogenic agents. J Ethnopharmacology, 12: 337-344.
- Alvarez A, Hermenegildo C, Issekutz AC, Esplugues JV, Sanz MJ, 2002. Estrogens inhibit angiotensin II-induced leukocyteendothelial cell interactions in vivo via rapid endothelial nitric oxide synthase and cyclooxygenase activation. Circ Res, 91: 1142-1150.
- Antus B,Hamar B,Kokeny G,Mucsi L,Nemes Z,Rosival L, 2003 .Estradiol is nephroprotective in the rat remnant kidney. Nephrol Dial Transplant ,18: 54-61.
- Bhathena SJ and Velasquez MT, 2002. Beneficial role of dietary phytoestrogens in obesity and diabetes. Am J Clin Nutr, 76: 1191-201.
- Baylis C. 1994. Age-dependent glomerular damage in the rat. Dissociation between glomerular injury and both glomerular hypertension and hypertrophy. Male gender as a primer risk factor. J Clin Invest, 94: 1823-1829.
- Bekhradi R. 2004. New treatment plant.1st ed.Bekhradi pub, P 61-73.
- Boskabady MH, Khatami A, Nazari A, 2002. Possible mechanism (s) relaxant effects of *Foeniculum vulgare* on guinea pig tracheal chains. Pharmazie, 59: 561-564.

AJP, Vol. 4, No. 2, Mar-Apr 2014

- Castro AF, Coresh J. 2009. CKD surveillance using laboratory data from the populationbased National Health and Nutrition Examination Survey (NHANES). Am J Kidney, 53: S46-55.
- Chadban S, 2010. Assessment of kidney function in type 2 diabetes, Nephrology, 15: S14G-S161.
- Choi EM and Hwang JK. 2004. Antiinflammatory analgesic and antioxidant activities of the fruit of *Foeniculum vulgare*. Fitoterapia, 75: 557-565.
- Düsterberg B and Nishino Y, 1982. Pharmacokinetic and Pharmacological features of estradiol valerat. Maturitas, 4: 315-324.
- Ehrmann DA. 2005. Polycystic ovary syndrome. N Engl J Med, 352: 1223-1236.
- Engmann L, Maconochie N, Sladkevicious P. 2005. The outcome of in-vitro fertilisatio treatment in women with polychystic ovaries. Repro biomed online, 6: 181-184.
- Engmann L, Maconochie N, Sladkevicius P, Bekir J, Campbell S, Tan SL. 1999. The outcome of in-vitro fertilization treatment in women with sonographic evidence of polycystic ovarian morphology. Hum Reprod, 14: 167-171.
- European Food Safety Authority (EFSA), 2009. Advice on the EFSA guidance document for the safety assessment of botanicals and botanical preparations intended for use as food supplements, based on real case studies. EFSA Journal, 7:280.
- Franks S. 1995. Poly cystic ovaries. N Engl J Med, 333: 853-861.
- Hemati A, Azarnia M. 2012. Effect of the Hydroalcoholic Extract of Heracleum persicum (Golpar) on Folliculogenesis in Female Wistar Rats. Int J Food Sci, 14: 47-52.
- Khani B, Mehrabian F, Khalesi E, Eshraghi A, 2011. Effect of soy phytoestrogen on metabolic and hormonal disturbance of women with PCOS. J Res Med Sci, 16: 297-230.
- Lau DC, Yan H, Dhillon B, 2006. Metabolic syndrome: a marker of patients at high cardiovascular risk. Can J Cardiol, 22: 85B-90B.

- Mirzayi F, Kazemi N. 2008. Prevalence of polycystic ovary syndrome in women with type 2 diabetes in Kerman, Iran. Metab Syndr Relat Disord, 6:215-217
- Negulescu O, Bognar I, Lei J, Devarajan P, Silbiger S, Neugarten J. 2002. Estradiol reverses TGF-beta1-induced mesangial cell apoptosis by a casein kinase 2-dependent mechanism. Kidney Int, 62: 1989-1998.
- Oktay M, Gulcin I, Irfan O. 2010. Determination of in vitro antioxidant activity of *fennel* seeds extracts. Food Sci Technol, 43: 1000.
- Ostad SN, Soodi M, Shariffzadch M, Khorshidi N, Marzban H. 2001. The effect of *fennel* essential oil on uterine contraction as a model for dysmenorrhea, pharmacology and toxicology study. J Ethnopharmacol, 76: 299-304.
- Ozbek H, Ugras S, Dulger H, Bayram I, Tuncer I, Ozturk G. 2003. Hepatoprotective effect of *Foeniculum vulgare* essential oil. *Fitoterapia*, 74: 317-319.
- Quan A, hakravarty S, Chen JK, Chen JC, Loleh S, Saini N, Harris RC, Capdevila J, Quigley R. 2004. Androgens augment proximal tubule transport. Am J Physiol Renal hysiol, 287: F452–F459.
- Quinkler M, Bumke-Vogt C, Meyer B, Bahr V, Oelkers W, Diederich S. 2003. The human kidney is a progesterone-metabolizing and androgen producing organ. J Clin Endocrinol Metab, 88: 2803-2809.
- Ramawat KG, Goyal s. 2008. The Indian herbal drugs scenario in global perspectives. In Bioactive Molecules and Medicinal Plants. Springer-Verlag, Berlin, Heidelberg, 325-347.
- Ribstein J, Halimi JM, du Cailar G, Mimran A. 1999. Renal characteristics and effect of angiotensin suppression in oral contraceptive users. Hypertension, 33: 90-95.
- Robert J and Anneloe E. 2008. Recomended therapies for metabolic defects in pcos. Contemporary Enderinology, 159-279.
- Rosenblum ER, Saubern RE. 1993. Assessment of the estrogenic activity of phytoestrogenes isolated from bourbon and beer. Alcholelin Exp Res, 17: 1207-1209.
- Siahi M, Shiravi A, Heydari M. 2009. Effect of *fennel* hydro extract of fennel on prolactin

AJP, Vol. 4, No. 2, Mar-Apr 2014

and lactation in female Rat. J Damghan univ 1: 55-63.

- Silbiger SR and Neugarten J. 1995. The impact of gender on the progression of chronic renal disease. Am J Kidney Dis, 25: 515-533
- Stevenson FT, Wheeldon CM, Gades MD, Kaysen GA, Stern JS, van Goor H. 2000.

Estrogen worsens incipient hypertriglyceridemic glomerular injury in the obese Zucker rat. Kidney Int, 57: 1927-1935.